



Volume 17, Nomor 1, 2020

p-ISSN 1693-5683

e-ISSN 2527-7146

JURNAL FARMASI SAINS DAN KOMUNITAS

Journal of Pharmaceutical Sciences & Community



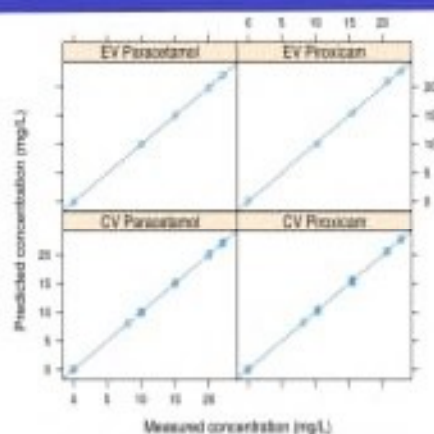

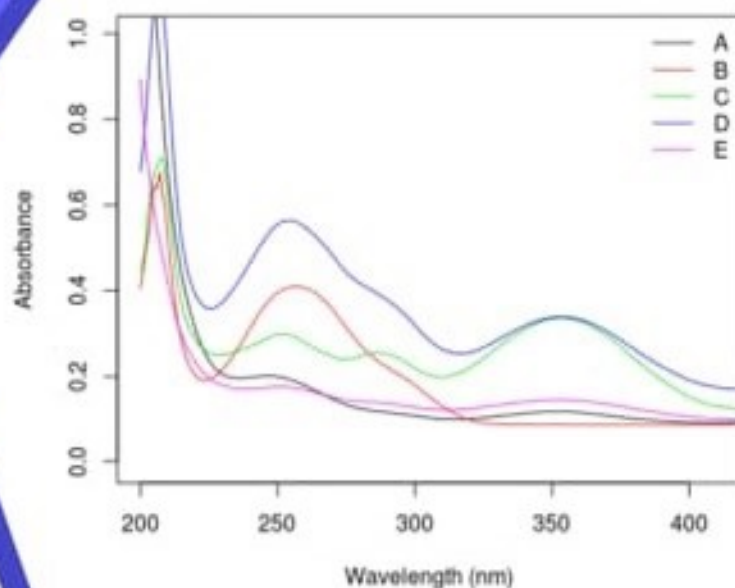

Accredited by RISTEKDIKTI
No. 30/E/KPT/2018





Vol 17, No 1 (2020)

Table of Contents

Articles

MOLECULAR DYNAMICS STUDIES OF FULL HUMAN MATRIX METALLOPROTEINASE 9 LIGANDED WITH N-HYDROXY-2-[(4-PHENYLPHENYL) SULFONYL-PROPAN-2-YLOXYAMINO] ACETAMIDE

Roy Gunawan Wicaksono, Maywan Hariono, Enade Perdana Istyastono

PDF
1-7

[THE INFLUENCE OF B-CYCLODEXTRIN CONCENTRATIONS AS LIGANDS ON INCLUSION COMPLEXES TO INCREASE THE SOLUBILITY OF IBUPROFEN](#)

Rahmah Elfiyani, Anisa Amalia, Alvin Integra

PDF
8-19

[STUDY OF PEAK EXPIRATORY FLOW RATE AMONG VEGETABLE FARMERS USING PESTICIDES IN BOYOLALI DISTRICT, CENTRAL JAVA, INDONESIA](#)

Manggala Sariputri, Ari Probandari, _ Hartono, Eti Poncorini Pamungkasari, Isna Qadrijati

PDF
20-29

[HERBS USED AS ANALGESIC BY DAYAK TRIBE IN NORTH KALIMANTAN INDONESIA](#)

Irma Novrianti, Faizal Mustamin, Suharjono Suharjono

PDF
30-40

[COMBINATION UV-VIS SPECTROSCOPY AND PARTIAL LEAST SQUARE FOR DETECTING ADULTERATION PARACETAMOL AND PIROXICAM IN TRADITIONAL MEDICINES](#)

Pretty Falena Atmanda Kambira, Dion Notario, Untung Gunawan, Sherina Dhamayanti, Raymunanda Widya Kimla Ningrum, Sondang G.O. Ambarita, Grafty Polin

PDF
41-50

[THE EFFECT OF TEMPEH EXTRACT GEL ON WOUND HEALING IN DIABETES RAT: OVERVIEW OF TISSUE COLLAGEN, WOUND CLOSURE, EPITHELIALIZATION AND CAPILLARIZATION](#)

Ignasius Adi Kurniawan, Rini Dwiastuti, Sri Hartati Yuliani

PDF
51-58

[THE USE OF INTERNET AND SOCIAL MEDIA FOR DRUG INFORMATION SERVICES IN PHARMACIES IN YOGYAKARTA PROVINCE: A STUDY OF ASTHMA CARE](#)

Fajar Ira Juwita, Aris Widayati, Enade Perdana Istyastono

PDF
59-68

Focus and Scope

Author Guidelines

Online Submission

Editorial Team

Publication Ethics

Journal History

Order Journal

Visitor Statistics

USER

Username

Password

☐ Remember me

NOTIFICATIONS

- [View](#)
- [Subscribe](#)

JOURNAL CONTENT

Search

Search Scope

All

Browse

- [By Issue](#)
- [By Author](#)
- [By Title](#)
- [Other Journals](#)

TOOLS





This work is licensed under a [Creative Commons Attribution 4.0 International License](#).

00055762 [JPSC Stats](#)



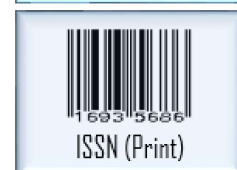

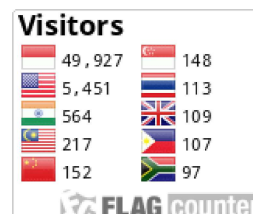

KEYWORDS

[Eurycoma longifolia](#)
[adherence](#) [analgesic](#)
[analysis](#) [antioxidant](#)
[aqueous extract](#) [asthma](#)
[breast cancer](#) [carbon](#)
[tetrachloride](#) [co-processed](#)
[excipient](#) [cream](#) [flavonoid](#)
[gel](#) [hypertension](#)
[liposome](#) [particle size](#)
[physical activity](#) [self-](#)
[medication](#) [sonication](#)
[tempeh extract](#) [virtual](#)
[screening](#)



Editorial Team

Editor in Chief

Enade Perdana Istyastono, Faculty of Pharmacy, Universitas Sanata Dharma, Indonesia

Vice Editor in Chief

Aris Widayati, Faculty of Pharmacy, Universitas Sanata Dharma, Indonesia

Advisory Editorial Board

Yosef Wijoyo, Faculty of Pharmacy, Universitas Sanata Dharma, Indonesia
Maywan Hariono, Faculty of Pharmacy, Universitas Sanata Dharma, Indonesia
Phebe Hendra, Faculty of Pharmacy, Universitas Sanata Dharma, Indonesia
Florentinus Dika Octa Riswanto, Faculty of Pharmacy, Universitas Sanata Dharma, Indonesia
Fenty Fenty, Faculty of Pharmacy, Universitas Sanata Dharma, Indonesia
Dewi Setyaningsih, Faculty of Pharmacy, Universitas Sanata Dharma, Indonesia

Managing Editor

Michael Raharja Gani, Faculty of Pharmacy, Universitas Sanata Dharma, Indonesia
Dina Christin Ayuning Putri, Faculty of Pharmacy, Universitas Sanata Dharma, Indonesia
Leonardus Susanto Utomo, Faculty of Pharmacy, Universitas Sanata Dharma, Indonesia

Editorial Board

Aty Widyawaruyanti, Faculty of Pharmacy, Universitas Airlangga, Indonesia
Auliya A. Suwantika, Faculty of Pharmacy, Universitas Padjadjaran, Indonesia
Bandana Saini, Faculty of Pharmacy, University of Sydney, Australia
Christine Patramurti, Faculty of Pharmacy, Universitas Sanata Dharma, Indonesia
Erna Tri Wulandari, Faculty of Pharmacy, Universitas Sanata Dharma, Indonesia
Irma Melyani Puspitasari, Faculty of Pharmacy, Universitas Padjadjaran, Indonesia
Monet M. Loquias, College of Pharmacy, University of the Philippines, Philippines
Phayom Sookaneknun, Faculty of Pharmacy, Mahasarakham University, Thailand
P.T. Thomas, Faculty of Health and Medical Sciences, Taylor's University, Malaysia
Rano Kurnia Sinuraya, Faculty of Pharmacy, Universitas Padjadjaran, Indonesia
Rizky Abdulah, Faculty of Pharmacy, Universitas Padjadjaran, Indonesia
Sri Hartati Yuliani, Faculty of Pharmacy, Universitas Sanata Dharma, Indonesia
Titien Siwi Hartayu, Faculty of Pharmacy, Universitas Sanata Dharma, Indonesia
Yashwant Pathak, College of Pharmacy, University of South Florida, United States
Yustina Sri Hartini, Faculty of Pharmacy, Universitas Sanata Dharma, Indonesia



Jurnal Farmasi Sains dan Komunitas (Journal of Pharmaceutical Sciences and Community)

Published by Faculty of Pharmacy, Universitas Sanata Dharma Yogyakarta



This work is licensed under a Creative Commons Attribution 4.0 International License.

00066842 JPSC Stats

- Focus and Scope
- Author Guidelines
- Online Submission
- Editorial Team
- Reviewers
- Publication Ethics
- Journal History
- Order Journal
- Visitor Statistics

USER

Username

Password

☐ Remember me

Login

- NOTIFICATIONS
- View
 - Subscribe

JOURNAL CONTENT

Search

Search Scope

Search

- Browse
- By Issue
 - By Author
 - By Title
 - Other Journals

TOOLS



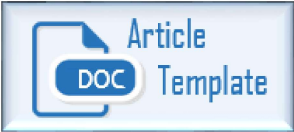

THE EFFECT OF TEMPEH EXTRACT GEL ON WOUND HEALING IN DIABETES RAT: OVERVIEW OF TISSUE COLLAGEN, WOUND CLOSURE, EPITHELIALIZATION AND CAPILLARIZATION

Ignatius Adi Kurniawan, Rini Dwiastuti, Sri Hartati Yuliani^{*)}

Magister Program of Pharmacy, Universitas Sanata Dharma, Kampus III Paingan Maguwoharjo
Depok Sleman Yogyakarta, 55282, Indonesia

Received January 13, 2020; Accepted January 15, 2020

ABSTRACT

The development of wound healing preparations in diabetes conditions needs to be done because the wound healing process in the respective conditions requires longer time. The aim of this study is to measure the effect of *tempeh* extract gel containing genistein on wound healing in diabetes rats by observing the response parameters of collagen expression, wound closure speed, epithelialization, and capillarization of wound tissue. The results of testing wound closure using a base gel treatment, *tempeh* extract gel 2.5%, 5%, 7.5% and without treatment indicated that the treated groups of *tempeh* extract gel 5% and 7.5% have significant effect on diabetes wound healing in the tested animals. This indication is strengthened by the results of the non-treatment groups statistical test with the 5% and 7.5% *tempeh* extract gel treatment which showed significant difference in influencing the wound closure response, epithelialization and collagen formation in tissue. The results of the statistical in group without treatment with the base treatment group without extract gel and *tempeh* extract gel 2.5% showed no significant difference in influencing the wound closure response, epithelialization and collagen formation. Statistical test results on capillarization responses indicated that the results were not significantly different from all treatment groups.

Keywords: diabetes; gel; *tempeh* extract; wound closure; wound healing.

INTRODUCTION

Diabetes Mellitus (DM) is a metabolic disorder caused by a decrease in the amount of insulin production from pancreatic cells. It is a chronic metabolic disorder in which the pancreas does not produce enough insulin or the body cannot use the available insulin effectively. This condition could increase glucose concentration in the blood (hyperglycemia). Indonesia ranks number 7 for the number of people with DM in the world. The cases of diabetes ulcer were found in 15% of people with DM in the world (Utami and Karim, 2014). DM conditions can cause disruption on wound healing process. Longer wound healing time is influenced by the increase of matrix metalloproteinase (MMP)

and fibroblast activities in forming collagen (Sharp and Jane, 2011).

Tempeh is food made of soy that is very easy to get in Indonesia. The process of boiling and processing soybeans into *tempeh* can increase the level of isoflavones from soybeans (Utari, 2010). Genistein is one of the isoflavone compounds contained in soybeans that can be extracted and isolated (Agrawal *et al.*, 2015). Genistein is known to have an influence on wound healing through various mechanisms. Administration of gel containing genistein can accelerate the wound healing process in experimental animals (Emmerson *et al.*, 2010). The treatment of genistein is known to influence the wound healing process in test animals with DM conditions (Tie *et al.*, 2013).

^{*)}Corresponding author: Sri Hartati Yuliani
Email: srihartatiyuliani@usd.ac.id

Genistein contained in *tempeh* extract needs to be developed into a topical dosage form. So, it is necessary to conduct a test to measure *tempeh* extract effect in topical preparations on wound healing process in experimental animals with DM. The effect of administration is seen from the amount of collagen formed in wound healing.

The development of wound healing preparations in diabetes conditions needs to be done because wound healing process in diabetes conditions often encounters obstacles. It causes healing process to take a longer period. These obstacles include an increasing potential for infection due to decreasing neutrophil migration and prolonged inflammation. In this study, the observation of wound healing activities in diabetic rats was done by giving *tempeh* extract gel. This study aims to look at the effect of *tempeh* extract gel preparations to wound healing in diabetic rats with qualitative and quantitative observation parameters. The measured parameters to be observed were the collagen expression response, wound closure, epithelialization, and capillarization of wound tissue in the presence of *tempeh* extract gel containing genistein. The preparations used in this study were hydrogels, a form of preparation that can be used for wound care. This preparation has several benefits in closing wounds, maintaining moisture, and delivering medicinal ingredients (Gupta *et al.*, 2011).

METHODS

Materials and Instrument

The materials included enistein-standardized *tempeh* extract with levels of 429,055 µg/ mL, ethanol, water, buffer citrate, streptozotocin (Cayman Chemical_USA), injection ketamine (Generic®), neutral buffer formalin 10%, and xylene. Test animals of male Wistar strain rats aged 2 months with a weight range of 150-180g was obtained from the Center for Food and Nutrition of Gadjah Mada University Yogyakarta, masson thricrome (Bio-Optica_Italia).

Test Animal

The tested animals were male Wistar strain rats placed in individual cages maintained at

room conditions of 25 ± 2 ° C with a relative air humidity of 75%. The weight control of the tested animals was carried out by weighing them from time to time. Tested animals' bodies weighed between 170-200g.

Induction of animal diabetic try

Experimental animals were induced with Streptozotocin (STZ) with a single dose of 45mg/kg. Induction was carried out by injection of i.p STZ solution in citrate buffer (0.1M) pH 4.5. The STZ solution was made an hour before the induction by dissolving STZ in a cold buffer solution (Etuk, 2010).

Measurement of blood glucose levels in experimental animals

Glucose level measurements were performed after three days of induction with STZ. Blood sampling was done 4 days after STZ induction treatment. The rat blood was taken from the retro-orbital plexus, held in a 1.5ml microtube, and let standing for 30 minutes. Blood samples were centrifuged for 15 minutes at 4,000 rpm. The obtained serum was measured on its glucose levels based on the workings of the GOD FS reagent (Diasys®). Blood sugar levels used in this study were >200 mg/dl (Martsiningsih 2016).

Wound making and measurement of test responses

Experimental animals were anesthetized with ketamine injection at a dose of 50 mg/kg by administering intramuscular (i.m) (Kintoko, 2017). After the animal lost consciousness, the rat's back hair was shaved and wounded using a 5 mm diameter punch biopsy (Júnior *et al.*, 2011).

Grouping of Tested Animals

Tested animals were grouped into five. Each group made replication of three tested animals. The division of the observation group is as follows: DM1 group: Basis Treatment; DM2 group: Formula 1 (F1) with extract content of 2.5%; DM3 group: Formula 2 (F2) with extract content of 5%; DM4 group: Formula 3 (F3) with extract content of 7.5%; and DM5 group: No Treatment. Administration

of preparations containing genistein gel was done every 12 hour in the morning and evening. The amount applied was as much as ± 25 mg in the wound area.

Observation of collagen expression and epithelialization

Injured skin samples were fixed using 10% of formalin neutral buffer. Then, the sample was put in distilled water for 15 minutes and conditioned dehydrated with the addition of ethanol in stages; 70%, 80%, and 96%. The samples were clarified using xylol and printed on paraffin blocks. The slide cutting was done using a microtome with a thickness of 5-6 μ m. Paraffin pieces were stretched in warm water to prevent creases. The preparation was removed using a beaker and dried in 60°C oven. HE staining was carried out on preparations to evaluate closure of dermis tissue and perform the remodeling stage (Febram, 2010). Collagen observations were carried out by Masson

Thricrome staining based on the workings of the Masson Thricrome Goldner (Bio-Optica®) kit (Suvik, 2012). Furthermore, observations were made using a microscope with a magnification of 10 x 10 times to see the collagen and epithelialization scores. The result is shown in Table 1.

Observation of wound closure

The observation of wound closure was done by measuring the diameter of the initial wound area and wound area on the day of observation. The diameter was obtained from the average of two wound areas on the right and left-back of the tested animal (Kintoko, 2017). The percentage measurements of wound closure (WC) were calculated using the following formula:

$$WC = \frac{\text{initial wound area} - \text{wound area on the day}}{\text{initial wound area}} \times 100\% \quad \dots\dots\dots 1$$

Table 1. Histological assessment

Parameter and description	Score
The degree of collagen formation	
a. Collagen appears very dense/ small visual field (density <75%)	4
b. Collagen appears solid/ small visual field (density> 50% - 75%)	3
c. Collagen appears to be less dense/ small visual field (density> 25% -50%)	2
d. Collagen appears to be very dense/ small visual field (density <25%)	1
The degree of epithelialization	
a. High epithelialization/ microscope field of view	4
b. Normal epithelialization/ microscope field of view	3
c. Low epithelialization/ microscope field of view	2
d. There is no epithelialization/ microscope field of view	1
Total new blood vessel formation	
a. More than 4 new blood vessels/ microscope field of view	4
b. 2-4 new blood vessels/ microscope field of view	3
c. 1-2 new blood vessels/ microscope field of view	2
d. There are no new blood vessels/ microscopic field of view	1

Data analysis

The results of the research data were analyzed using the Shapiro-Wilk test to determine the normality of data distribution. If abnormal data distribution was found, a Kruskal-Wallis analysis was used and a significant difference in results was followed by a Post-Hoc Test

RESULTS AND DISCUSSION

Blood glucose levels in experimental animals

Diabetes in rat tested animals is a condition in which the rats have blood glucose levels above 200 mg/dl. In this study measurements of serum blood levels of rats were carried out to measure blood glucose levels on day 0, 3, 7 and 14. The blood sugar level tests on the animals within measurements of 0, 3, 7, 14 were >200 mg/dl. This condition was created to ensure that the tested animals experienced diabetes during wound healing test period.

High glucose level in diabetes has an effect on the wound healing process. High blood glucose causes decreasing neutrophils and macrophages migration leading to increasing potency for infection and prolongation of inflammatory conditions. The expression of TNF- α (Tumor Necrosis Factor-Alpha) will increase during ulcers. The high TNF- α increases apoptosis and decreases fibroblast proliferation (Rosyid, 2016). Decreasing number of fibroblasts causes the synthesis of collagen in the wound area will also decrease. The high expression of MMP (Matrix Metalloproteinase) in a diabetes condition has worsen the wound healing process. MMP has cause some ECM (extracellular matrix) degradation including collagen.

Response toward wound closure, collagen synthesis, epithelialization, and tissue capillarization

The stages of the wound healing process are grouped into four stages namely, hemostasis, inflammation, proliferation, and remodeling (Velnar *et al.*, 2009). Hemostasis

stage occurs in the initial stage after the injury. Inflammation in the wound area is characterized by the increase of neutrophil and macrophage activity in the wound area. Formation of new blood vessels and fibroblasts occurs at the stage of proliferation. In addition, epithelial tissue begins to form from the edge of the wound. In the remodeling stage, collagen synthesized by fibroblasts will bond together and crowd increasingly. At this stage, the epithelial tissue forms thickens and closes the wound surface area (Baltzis *et al.*, 2014).

The speed of wound closure is indicated by the closure of the wound surface caused by the process of epithelial cell formation on the wound surface. From the results of experiments on the gel base group, there are test subjects who did not experience the wound healing process. This condition is shown by the the size of the wound diameter which did not decrease. The highest rate of wound closure was achieved in the 7.5% extract gel group.

From the results of the measurement of wound closure speed, the calculation results are obtained as in Table 2. The results of statistical analysis using the Kruskal-Wallis test ($p < 0.05$) shows a significant difference in the treatment group of 5% extract gel, and 7.5% extract gel against the group without treatment. In 2.5% extraction gel treatment group and base treatment group, there was no significant difference in the group without treatment.

Genistein is the main isoflavone compound contained in *tempeh* extract. The compound belongs to the phytoestrogen group found in soybean seeds. Estrogen affects the speed of wound closure by increasing mitogenesis and migration of keratinocytes. Estrogen interacts with Estrogen Receptor Beta (ER β) thereby affecting the pattern of differentiation and proliferation activity of keratinocytes (Horng *et al.*, 2017). Keratinocytes has migrated from the edge of the wound area to the center. Increased proliferation and migration activity of keratinocytes will accelerate the narrowing of the wound area resulting in wound closure.

Table 2. Result of wound closure, collagen synthesis, epithelialization, and capillarization.

Group	Wound Closure (%) ±SD	Collagen Score ± SD	Epithelialization Score ± SD	Capillarization Score ± SD
DM1	16,23±4,07	1,11±0,33	6,00±2,64	8,33±4,61
DM2	48,99 ± 7,72	1,22±0,44	6,66±0,57	9,66±3,21
DM3	91,89±14,05 *	3,00±0,50*	7,33±2,31*	8,66±3,05
DM4	94,68 ±9,21*	3,67±0,50*	7,33±1,53*	7,66±3,21
DM5	33,82 ±10.30	1,67±1,00	5,00±1,73	5,66±2,51

Information: *significant difference ($p < 0.05$) to the DM5 group.

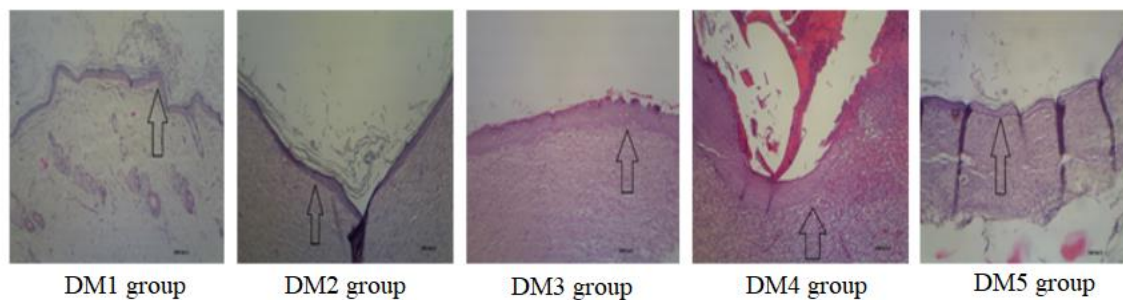

**Figure 1.** Microscopic images of epithelialization in each group

Histological observation of tissue samples was made to observe the wound healing process from the process of epithelial tissue formation, blood vessel formation, and collagen. This observation is followed by a scoring assessment of the formation of epithelial cells, blood vessels and collagen.

Wound closure can occur when epithelial cells, formed due to keratinocyte differentiation, migrate over the provisional matrix headed to the middle of the wound. Epithelial cells will meet in the middle area of the wound, so that cell migration will stop. Then, the formation of basement membrane will start accordingly. The thickness of the epithelial tissue is done by measuring the image using the help of image raster. The appearance of epithelial tissue can be shown by the arrows in Figure 1.

The results of statistical analysis using ($p < 0.05$) showed a significant difference in the degree of epithelialization from the formula 5% extract content and 7.5% extract content of the treatment group. Whereas in the test group with basis application, giving formula 2.5% extract content did not have significant differences in the group without treatment.

Giving *tempeh* extract with levels of 5% and 7.5% extract contents has an influence on the degree of epithelialization in the wound healing process. *Tempeh* extract contains genistein which has a mechanism for increasing the degree of epithelialization that depends on keratinocyte cells, fibroblasts, and macrophages. Migration of epithelial cells into the wound surface is one of the keys in the process of re-epithelialization. The speed of cell migration is influenced by the presence of estrogen (Emmerson *et al.*, 2010).

Formation of new blood vessels has a major role in the process of wound healing. The presence of blood vessels in the wound area will increase the wound healing process. Blood vessels contribute to the supply of blood, oxygen, and nutrients to the injured area. Blood vessels will be seen by the presence of red blood cells in the observation of histological preparations as shown in Figure 2. From the results of the study, there were no significant differences in the formation of blood vessels from each test group. Giving *tempeh* extract gel preparations in the base treatment group, levels of 2.5%, 5%, and 7.5% extract content did not provide significantly different results compared to the group without treatment.

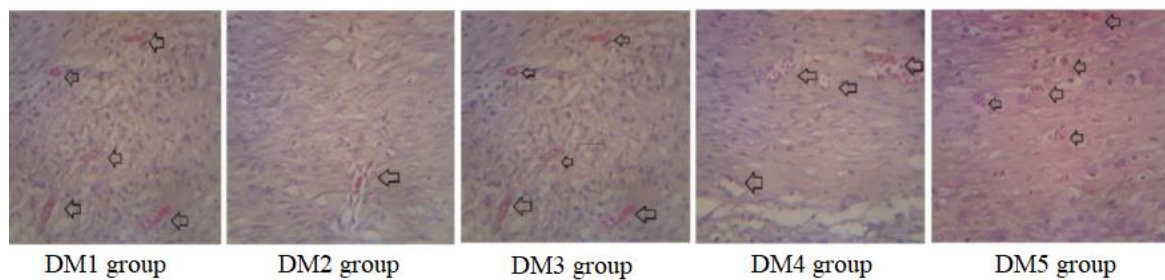

Figure 2. Capillary microscopic depictions of each group

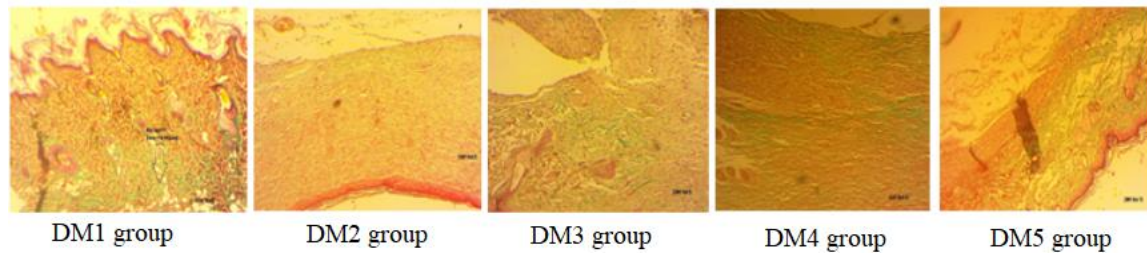

Figure 3. Microscopic picture of collagen in each group

Collagen is one of the proteins that make up the skin. Collagen fibers have a strong resistance to pressure. The more collagen found in the tissue, the stronger the tissue is against pressure. Collagen observations were carried out by staining using Masson Trichrome Goldner. The results of collagen staining provide a visualization of the green color in the histological preparations as shown in Figure 3. The more green color that appears shows the greater amount of collagen contained in the test tissue.

From the results of collagen analysis, it showed a significant difference in collagen expression in the test group. The 5% formula group and 7.5% extract content formula group had significant differences in the expression of collagen groups without treatment. The test group giving the basis and formula 2.5% extract content did not show any significant difference to the group without treatment.

The content of genistein contained in *tempeh* extract has an influence on collagen synthesis. From previous studies, genistein has an effect on collagen synthesis by binding to estrogen receptors and inhibiting tyrosine kinase (Irrera *et al.*, 2017). The effect of genistein in *tempeh* extract on collagen synthesis is thought to be related to the mechanism of shortening the inflammatory phase so that the synthesis of fibroblasts in skin tissue increases. Fibroblasts are cells that produce collagen, so an

increase in the number of fibroblasts in the tissue causes an increase in the amount of collagen.

In the condition of diabetes, the formed collagen is degraded due to high MMP in the tissue. The reduced amount of collagen will make the tissue more fragile. Hence, the wound that has been covered becomes more easily open again. With the high amount of collagen in the wound area, it is expected to increase the tissue's resistance to pressure on the skin.

From the results of testing, the wound closure using a gel base treatment, gel 2.5% *tempeh* extract content, gel 5% *tempeh* extract content, gel 7.5% *tempeh* extract content and without gel treatment, indicating the treatment group gel 5% and 7.5% *tempeh* extract content treatment can affect diabetes wound healing in test animals. This is based on the results of the statistical test of the untreated group with the treatment group of gel 5% *tempeh* extract content and 7.5% *tempeh* extract content treatment showing significantly different results in influencing the wound closure response, epithelialization and collagen formation. While the statistical results of the untreated group with the base treatment group without extracts and gel 2.5% *tempeh* extract content treatment showed no significant difference in influencing the wound closure response, epithelialization and collagen formation. The results of statistical tests in

influencing capillarization responses indicate the results were not significantly different from all treatment groups.

CONCLUSION

The results of testing the wound closure using a base gel treatment, gel 2.5% *tempeh* extract content, gel 5% *tempeh* extract content, gel 7.5% *tempeh* extract content and without treatment, indicate that the treatment group gel 5% *tempeh* extract content and 7.5% *tempeh* extract content treatment have a significant effect on diabetes wound healing in test animals based on the results of statistical tests. The untreated group with the treatment base gel without extract and gel 2.5% *tempeh* extract content treatment showed no statistically significant test results in influencing the wound closure response, epithelialization and collagen formation. In addition, all treatment groups did not show significant capillarization responses.

ACKNOWLEDGEMENT

The authors would like to express their gratitude to the Directorate General of Higher Education (KEMENRISTEK DIKTI) for funding this research through the Master Thesis Research scheme with research contract No: 029 / Penel./ LPPM-USD / IV / 2019, and to Maria Yolanda Intansari and Yosua Hengky Purwanto for assisting the laboratory technicians in this research.

REFERENCES

- Agrawal, S.S., Saxena, S., Sharma, A., 2015. Phytoestrogen “ Genistein ”: Its Extraction and Isolation from Soybean Seeds. *International Journal of Pharmacognosy and Phytochemical Research*, 7 (6), 1121–1126.
- Anwar, K., 2018. Aktivitas Gel Ekstrak Etanol Umbi Akar Tawas Ut (*Ampelocissus rubiginosa* L .) Terhadap Penyembuhan Luka Insisi Pada Tikus Wistar. *Traditional Medicine Journal*, 23 (April), 30–39.
- Baltzis, D., Eleftheriadou, I., Veves, A., 2014. Pathogenesis and Treatment of Impaired Wound Healing in Diabetes Mellitus: New Insights. *Advances in Therapy*, 31 (8), 817–836.
- Emmerson, E., Campbell, L., Ashcroft, G.S., Hardman, M.J., 2010. The phytoestrogen genistein promotes wound healing by multiple independent mechanisms. *Molecular and Cellular Endocrinology*, 321 (2), 184–193.
- Etuk, E.U., 2010. Animals models for studying diabetes mellitus Department of Pharmacology, College of Health Sciences, Usmanu Danfodiyo University,. *Agriculture and Biology Journal of North America*, 1 (2), 130–134.
- Febam, B., 2010. Aktivitas sediaan salep ekstrak batang pohon pisang ambon (*musa paradisiaca* var *sapientum*) dalam proses persembuhan luka pada mencit (*Mus musculus albinus*), *Majalah Obat Tradisional*, 15(3), pp. 121–137.
- Gupta, B., Agarwal, R., Alam, M.S., 2011. Hydrogels for wound healing applications. Biomedical Hydrogels: *Biochemistry, Manufacture and Medical Applications*. Woodhead Publishing Limited.
- Hornig, H. *et al.*, 2017. ‘Estrogen Effects on Wound Healing’, *International Journal of Molecular science*, pp. 1–14.
- Irrera, N., Pizzino, G., Anna, R.D., Vaccaro, M., Arcoraci, V., Squadrito, F., Altavilla, D., Bitto, A., 2017. Dietary Management of Skin Health : The Role of Genistein. *MDPI*, 1–10.
- Júnior, M.C.S., Colchon, P.H., Portes, A.G., 2011. Histological evaluation on Brazilian green propolis effect in tissue repair of wistar rats cutaneous wounds Histological Evaluation on Brazilian Green Propolis Effect in Tissue Repair of Wistar Rats Cutaneous Wounds, *Lat. Am. J. Pharm.* 30 (2): 383-7.
- Kintoko, 2017. Effect of Diabetes Condition on Topical Treatment of Binahong Leaf Fraction in Wound Healing Process Pengaruh Kondisi Diabetes pada Pemberian Topikal Fraksi Daun Binahong dalam. *Majalah Obat Tradisional*, 22 (August), 103–110.
- Martinsingsih, M.A., 2016. Gambaran Kadar Glukosa Darah Metode GOD-PAP (Glucose Oksidase – Peroxidase Aminoantipirin) Sampel Serum dan

- Plasma EDTA (Ethylen Diamin Tetra Asetat), *Jurnal Teknologi Laboratorium*, Vol.5, No.1, Maret 2016, pp. 45-48.
- Rosyid, F.N., 2016. Role of TNF- α in Diabetic Ulcer Healing Process. In: *The 2nd International Conference on Science, Technology, and Humanity*. 142–149.
- Sharp, A.N.U., Jane, C., 2011. Diabetes and its effects on wound healing. *Nursing Standard*, 25 (45), 41–47.
- Suvik, A., 2012. The Use Of Modified Masson's Trichrome Staining In Collagen Evaluation In Wound Healing Study, *Malaysian Journal of Veterinary Research*, Volume 3 No.1 January 2012, 39-47.
- Tie, L., An, Y., Han, J., Xiao, Y., Xiaokaiti, Y., Fan, S., Liu, S., Chen, A.F., Li, X., 2013. Genistein accelerates refractory wound healing by suppressing superoxide and FoxO1/iNOS pathway in type 1 diabetes. *Journal of Nutritional Biochemistry*, 24 (1), 88–96.
- Utami, D.T., Karim, D., 2014. Diabetes mellitus dengan ulkus diabetikum, *Jom Psik* Vol. 1 No. 2 Oktober 2014, 1–7.
- Utari, 2010. Tempe Terhadap Kadar Isoflavon, *PGM* 2010, 33(2): 148-153.
- Velnar, T., Bailey, T., and Smrkolj, V., 2009. The wound healing process: An overview of the cellular and molecular mechanisms. *Journal of International Medical Research*, 37 (5), 1528–1542.
- Yuliani, S.H., Gani, M.R., Istyastono, E.P., and Riswanto, F.D.O., 2018. Optimization of genistein and daidzein extraction from a *tempeh*-fermented product of soybean, *Journal of Pharmacy & Pharmacognosy Research*, 6 (4), 231–241.



UNIVERSITAS GADJAH MADA
LABORATORIUM PENELITIAN DAN PENGUJIAN TERPADU

KETERANGAN KELAIKAN ETIK
(Ethical Clearance)

No. Sertifikat : 00084/04/LPPT/X/2016

Komisi Ethical Clearance untuk penelitian praklinik Laboratorium Penelitian dan Pengujian Terpadu, Universitas Gadjah Mada, Yogyakarta, setelah mempelajari dengan seksama rancangan penelitian yang diusulkan, dengan ini menyatakan penelitian:

Judul Penelitian : Pembuatan dan Uji Aktivitas Sediaan Gel dan Patch
Diabetic Wound Healing

Peneliti Utama : Dr. Sri Hartati Yuliani, Apt.

Asal Instansi : Fakultas Farmasi, Universitas Sanata Dharma

Lokasi Penelitian : Laboratorium Imono, Fakultas Farmasi,
Universitas Sanata Dharma

Telah dinyatakan memenuhi persyaratan etik untuk penelitian pada hewan coba. Komisi Ethical Clearance mempunyai hak untuk melakukan pemantauan selama penelitian berlangsung. Apabila terjadi perubahan dalam hal jenis dan jumlah hewan coba serta metode perlakuan terhadap hewan coba, peneliti wajib mengajukan permohonan amandemen kepada Komisi Ethical Clearance.

Yogyakarta, 03 Oktober 2016

Komisi Ethical Clearance

Ketua,




Prof. Dr. Sugiyanto, Apt.,SU.